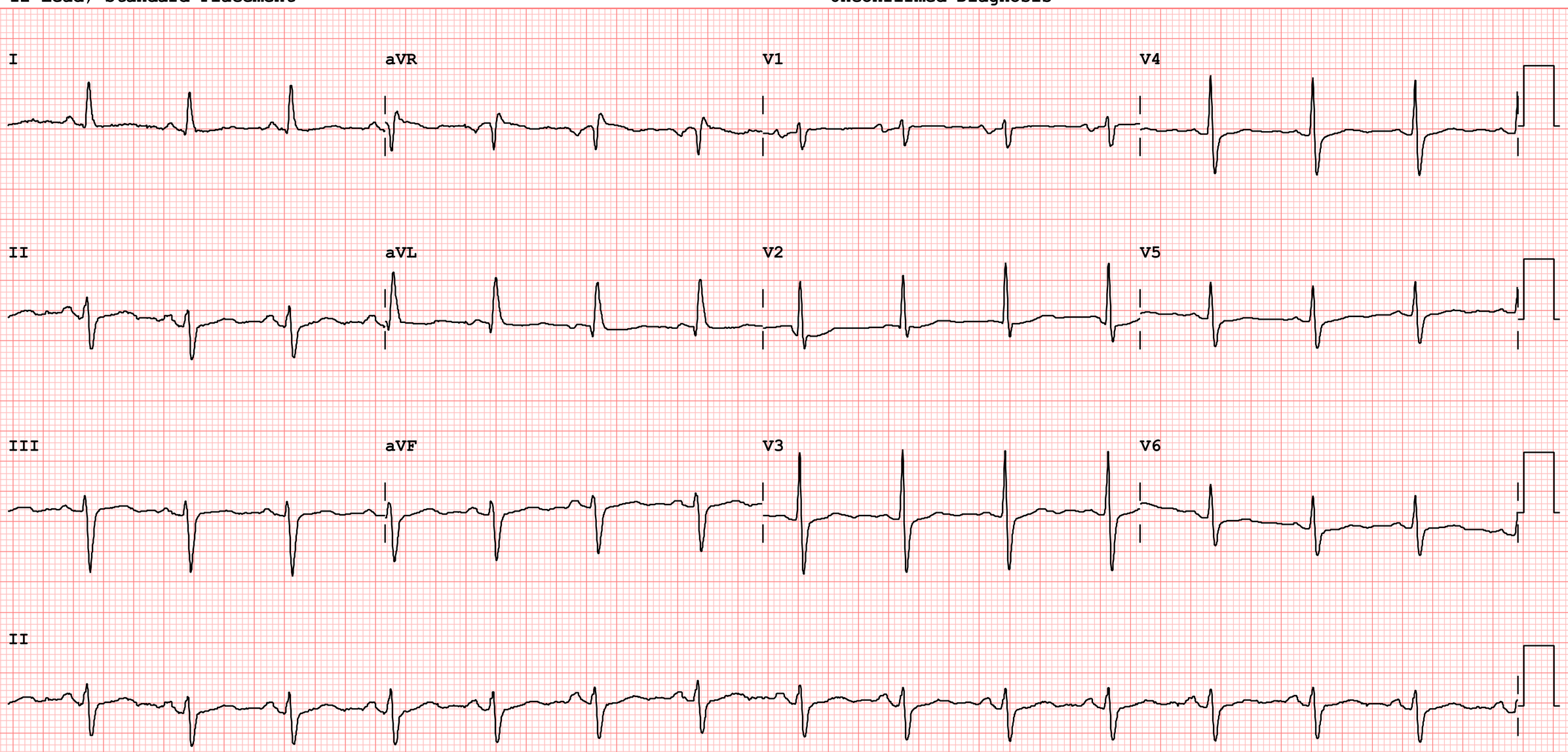
GOVINDAM SHESHAMMA 24/08/2022 10:34:08

70 Years Female SRINIVASA HEART CENTRE,HNK,WGL.

Rate	89	. SINUS RHYTHM.....normal P axis, V-rate 50- 99
RR	674	. LEFT ANTERIOR FASCICULAR BLOCK.....axis(240,-40), init forces inf
PR	156	. ABNORMAL R-WAVE PROGRESSION, EARLY TRANSITION.....QRS area>0 in V2
QRSD	98	. BORDERLINE T WAVE ABNORMALITIES.....T/QRS ratio < 1/20 or flat T
QT	376	. MINIMAL ST ELEVATION, LATERAL LEADS.....ST >0.06mV, I aVL V5 V6
QTcB	458	. BASELINE WANDER IN LEAD(S) V4,V5,V6
QTcF	429	
--AXIS--		
P	53	
QRS	-49	
T	62	

- ABNORMAL ECG -

12 Lead; Standard Placement Unconfirmed Diagnosis



Device: Speed: 25 mm/sec Limb: 10 mm/mV Chest: 10.0 mm/mV F 60~ 0.15-150 Hz 100B CL P?